





शरीरमार्ग चालु धर्मशाला

डा. बी. आर. अम्बेडकर संस्थान रोटरी कैंसर अस्पताल
Dr. B.R. Ambedkar Institute Rotary Cancer Hospital
अ.भा.आ.सं. अस्पताल/A.I.I.M.S. HOSPITAL

OPR-6

एकक/Unit

विभाग/Dept.

नाम/ N

DR. B.R.A. IRCH, AIIMS, NEW DELHI

IRCH No. 356437

Clinic Paediatric Medical Oncology Clinic

Deptt. MEDICAL ONCOLOGY

General

Reg. Date-03/11/2025

Clinic No. 2025/8457



UHD-108478059

Name EPSHA RAWAT

D/O- SUNIL KUMAR

Phone No. 8059655233

Address ASAWTA (160) PALWAL, HARYANA, INDIA

Sex/Age F/9Y

Room Board Room (Shift Morning)

Department

IN HOSPITAL PREMISES

/O.P.D. Regn. No.

जन्म तिथि / Date of Birth

निदान/ Diagnosis

B-LBL

दिनांक/ Date

03/11/25

Cyto
06/11/2025
R-15
8:30 AM

Block
retrieval

for NGS -
Acute leukemia
panel.

Teaching Block
10817

BMA + Flow

NGS - Requested, if marrow uninvolved

Karyotype - Bm.

PET Scan

Echo

उपचार Treatment

on 04/11/25
@ 8:30 am

NGS on biopsy block

CT Echo } (prior)

GO blood donation

(New emergency Blood Bank)

CB/CT/CT/VM

Biopsy block for leukemia panel NGS

Flow 10/11/25 = CB/CT/CT

PET, Bm reports

ANKSHA BHATIA NAIK
Resident Oncology
Dr. B.R. Ambedkar Institute of Medical Sciences

अंगदान-जीवन का बहुमूल्य उपहार / ORGAN DONATION-A GIFT OF LIFE

O.R.B.O., AIIMS, 26588360, 26593444, www.orbo.org Helpline-1060 (24 hrs.service)

बाहर से आने वाले रोगियों के लिए धर्मशाला की सुविधा उपलब्ध है / Dharamshala facility is available for outstation patients

ALL INDIA INSTITUTE OF MEDICAL SCIENCES (AIIMS)

New Delhi ,

LABORATORY OBSERVATION REPORT

UHID: 108478059

Name: Miss. EPSHA RAWAT

Sex: Female

Department: Medical Oncology

Unit In-charge:

Sample Received Time: 06/11/2025 02:59 PM

Reg Date: 22/07/2025 10:15 AM

Ward Name :CNT-5

Age: 9 years 3 months 15 days

Unit Name: Unit-I

Sample Collection Date 06/11/2025 12:12 PM

Report Time:08/11/2025 03:24 PM

Sample Details :LOI-061125099-AP (Bone Marrow) / Report Date:08/11/2025 03:24 PM

BMA PS (BMA PS)

Report:

Cellular particulate bone marrow preparation shows normal haematopoietic cells of all series with 16 to 20% lymphoid cells including few suspicious cells.

Peripheral blood smear is unremarkable.

Advice: Correlation with bone marrow biopsy for final comment on lymphoma infiltration.

Senior Resident: Dr Gaddam Pranitha

Consultant: Dr Ritu Gupta

Verification Comment:

Verified By

drgaddam

Authorized Signatory

Dr.RituGupta



DEPARTMENT OF OTORHINOLARYNGOLOGY & HEAD-NECK SURGERY
ALL INDIA INSTITUTE OF MEDICAL SCIENCES, NEW DELHI
Requisition form for audiometric evaluation

Name
Age/Sex
UHID
Otoscopy

Admitted pt.
Sasha Rawat
ay/f
108478059
CNT-5003 (Admitted pt.)

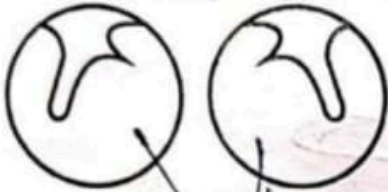

Weber
Rinne
ABC
Diagnosis
Requested by
Date

R/L TM intact
+ +
↓ ↓
Petroclival lesion
[Signature]

Audiogram No. 1488
Tested by *[Signature]*

Date 4/10/14
Audiometer 95161



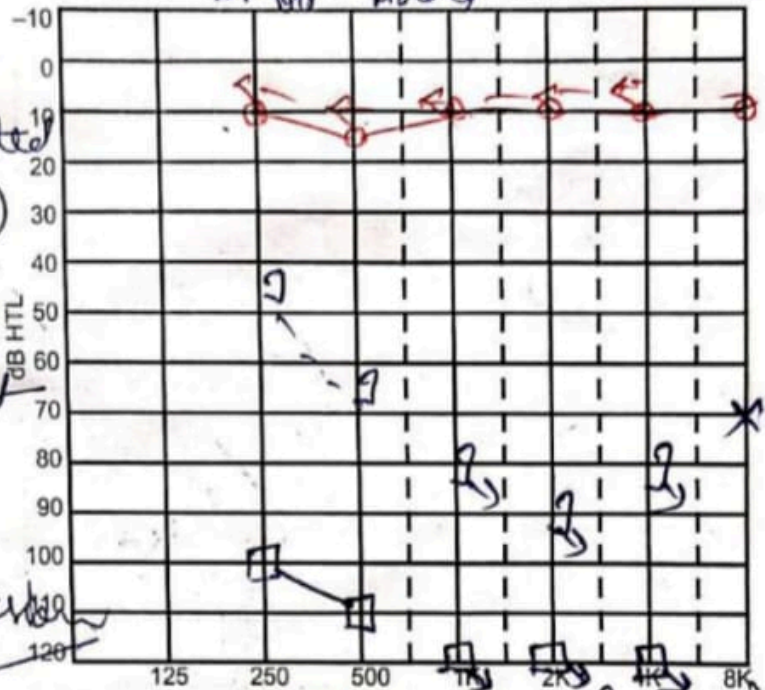

INVESTIGATION REQUIRED

- Pure Tone Audiometry ☐
- Speech Audiometry ☐
- Free Field Audiometry ☐
- Special Tests
 - Difference Limen (DL) ☐
 - SISI ☐
 - Tone Decay ☐
 - ABLB ☐
- Tinnitus Matching/ ☐
- Masking ☐
- BERA ☐
- Hearing Aid Trial ☐
- Real Ear Measurement ☐
- Others ☐

AUDIOMETRY KEY

- | A.C. | R | L |
|----------------|---|---|
| Unmasked | O | X |
| No response | O | X |
| A.C. | | |
| Masked | △ | □ |
| No response | △ | □ |
| B.C. (Mastoid) | | |
| Unmasked | < | > |
| No response | < | > |
| B.C. (Mastoid) | [|] |
| Masked | | |
| No response |] | [|

B.C. (Forehead)
Unmasked V
Free Field S

Reliability / Remarks: RE: Normal hearing
LE: - Profound hearing loss

Audiogram No.
Tested by *Weber*

Date
Audiometer



Reliability / Remarks: *[Blank]*

Impedance		RT	LT
Type		A	A
Compliance		0.51	0.58
Pressure		-36	-42
Reflex	IPSI	Abn	Abn
	CONTRA	Abn	Abn

हृदय वक्ष एवं तंत्रिका विज्ञान केन्द्र
ब० रो० वि०

अ० भा० आ० सं०, नई दिल्ली-110029
Cardiothoracic & Neurosciences Centre, O.P.D.

✓ 7988002702

दिनांक/Date	NS 2025/017/0010748	Neuro Surgery-II	
विभाग Deptt.	UHID: 108478059	Neuro Surgery	
	Date 22/07/2025	TUE, FRI	Gen
	Name EPSHA RAWAT	9Y /Female	उम्र Age
	D/O SUNIL KUMAR		
	Phone No. 8059655233		
	Consultant Room 20	Dr. ASHISH SURI	
यू०एच०आई० UHID No.	SR Room:		लिंग Sex
	Registration Time for	S/D/W	

निदान

Diagnosis

① Petroclival SOL ? neuritic
dement

22/7/25 CH/BS/MSX CLP/W Prothash

ft. clo ① hemipical spasm & VII palsy - 2ep
2 yr back now
both recovered
spontaneously

CEMRI Brain L T1 T2 iso ① Petro clival
CPA SOL
? yst

Adv L PTA - ENT

PFs x CH 34,500 - 40 - ①8 Ag.

DEPARTMENT OF NEURO SURGERY
ALL INDIA INSTITUTE OF MEDICAL SCIENCES
C.N. CENTRE

Ansari Nagar New Delhi-110029
Dated 30/9/25

ESTIMATE CERTIFICATE

Name of the Patients Epsha Ranaat Age 9 Sex F
UHD No. 108478059 Nature of disease Benign
Nature of surgery required Elect
Amount required for surgery 33,500/-

The above mentioned amount must be deposited in advance by bank draft drawn in favour of "AIIMS NEURO SURGERY PATIENT'S ACCOUNT". The charge are applicable from the date of admission to 7th post operative day and include the cost of consumables, routine radiology, laboratory and Histopathological investigation. The charges will not include any charges on account of MRI, Instrumentation, Aneurysm clip, Tissue Glue, Cell Saver Set or any special drug taken by patient for any condition unrelated to present disease and other special consumable if required during surgery.


CONSULTANT / SENIOR RESIDENT

OPERATION CHARGES OF NEURO SURGERY PATIENT'S

Burhole, Tracheostomy, E.V.D., Ommaya, I.C.P. Ligation.....	2,000/-
Shunt, D.B.S., Biopsy	5,000/-
Simple Spine. (No Instrumentation). B.P.I.....	10,000/-
Complex Spine (Laminoplasty). Simple Craniotomy +, (Any Instrumentation)	15,000/-
Complex Craniotomy & Epilepsy Surgery	20,000/-
Aneurysm Clip	7,000/- Extra
Cell Saver Set (Meditronic)	9,968/- Extra
Tisseel Glue (1 ml + 1ml = 2ml).....	6,510/- Extra
Tisseel Glue (2 ml + 2ml = 4ml).....	13,186/- Extra
Imported Shunt	60,000/- Extra
Floscal (5 ml)	12,810/- Extra
Duroform.....	5,700/- Extra

Important Instruction for Patient :

Please deposit the Demand Draft with a copy of the Estimate Certificate at Ground Floor, Cabin No. 3 and Window No. 1
Please bring two copies of payment slip alongwith payment for admission on given date.

DEPARTMENT OF NEUROSURGERY
AIIMS NEW DELHI

UHID : 108478059

S.NO

PATIENT NAME : EPSHA RAWAT

AGE : 9 YRS

SEX : FEMALE

W/O : SUNIL KUMAR

WARD : CNT 5

BED NO : 5003

ADDRESS : ASAWATA (160) PALWAL

PHONE NO : 8059655233

UNIT : II

CONSULTANT : PROF. ASHISH SURI

ASSISTANT SURGEON : DR. ABHISHEK KUMAR / DR. MUKUND R BOHRA

DIAGNOSIS : LEFT PETRO-CLIVAL SOL ? SMALL ROUND BLUE CELL TUMOR

SURGERY : LEFT RMSOC AND TUMOR DECOMPRESSION

BIOPSY : AWAITED;

FROZEN : SMALL ROUND BLUE CELL TUMOR

C/O SEVERE HEADACHE SINCE JUNE 2025,

A/W VOMITING AND FACIAL ASYMMETRY (DEVIATION TO LEFT)

HISTORY OF SIMILAR COMPLAINTS 4 YRS BACK WHICH RESOLVED ON ITS OWN (?
BELL'S Palsy).

NO H/O FEVER/ TRAUMA/ AMS/ LOC, NO KNOWN CO-MORBIDITIES

O/E : E4V5M6, PUPILS B/L NSRL,

VA : 6/6 B/L, NO FIELD CUTS.

DECREASED BLINKING OF LEFT EYE, LEFT SIDED PROFOUND HEARING LOSS

UVULA DEVIATED TO LEFT.

NO OTHER CRANIAL NERVE DEFICITS

POWER : 5/5 ALL 4 LIMBS, TONE NORMAL IN ALL 4 LIMBS

DTRs : 2+ IN ALL 4 LIMBS. PLANTARS B/L FLEXOR

NO CEREBELLAR / MENIGEAL SIGNS

BLOOD INVESTIGATIONS: PRE OP

POST OP

HB/TLC/PLT 14.3/15K/181K

13.6/12.5K/165K

UR/CRT/NA/K 14/0.4/137/3.1

15/0.4/136/3.0

PT/INR 11.0/0.97

12.1/0.99

CHEST XRAY : WNL

ECG : WNL

CEMRI BRAIN : 38X32X20MM EXTRA-AXIAL LESION EXTENDING FROM CLIVUS TO LEFT
PETROUS APEX, CAUDALLY TILL ANTERIOR MARGIN OF FORAMEN MAGNUM.



Dr. Chirag Bansal

डॉ. चिराग बंसल

जूनियर सजिस्ट (न्यूरो) / Senior Resident (NeCh)

Department of Neurosurgery

सर्जिकल न्यूरोलॉजी विभाग

ए. ए. ओ. पी. बिल्डिंग/A.I.I.M.S., New Delhi-110029

ABUTTING BASILAR ARTERY AND V4 SEGMENT OF LEFT VERTEBRAL ARTERY,
SPRAYING 5/6/7/8 CN AND ABUTTING 9/10 CRANIAL NERVES ? SMALL ROUND BLUE
CELL TUMOR ? PETROCLIVAL MENINGIOMA.

POST-OP NCCT HEAD : POST LEFT RMSOC CHANGES SEEN WITH GOOD OP CAVITY
AND SMALL RESIDUAL WITH VENTRICULOMAGALY. NO EVIDENCE OF EDH/ SDH/ IVH/
SAH/ ICH.

OPERATIVE PROCEDURE : 1

DATE : 13/10/2025

OPERATIVE PROCEDURE : LEFT RMSOC AND NEAR TOTAL TUMOR EXCISION
OPERATIVE FINDINGS : LEFT RMSOC DONE, LEFT TRANSVERSE AND SIGMOID
SINUS DEFINED. DURA WAS TENSE ON EXPOSURE. LEFT OCCIPITAL EVD INSERTED
AND CSF RELEASED TO LAX THE BRAIN. DURA OPENED IN C SHAPED MANNER. LEFT
CEREBELLAR HEMISPHERE RETRACTED MEDIANLY TO VISUALISE TUMOR. IT WAS
PINKISH RED, FLESHY, HIGHLY VASCULAR, SOFT, CUSA SUCKABLE, HAD POOR
PLANES WITH BRAINSTEM AND LCNs. TUMOR DECOMPRESSION ACHIEVED.
HEMOSTASIS SECURED, DUROPLASTY DONE USING PERICRANIUM GRAFT,
AUGMENTED WITH GLUE. BONE FLAP FIXED WITH MINIPLATE AND SCREWS.

COURSE IN HOSPITAL : UNEVENTFUL

CONDITION ON DISCHARGE : PATIENT IS E4V5M6, MOVING ALL 4 LIMBS, PUPILS B/L
NSRL, LEFT GRADE 2 FACIAL NERVE Palsy, REST NEUROLOGICALLY SAMR AS PRE-
OP. AMBULATORY, WOUND HEALTHY, FIT FOR DISCHARGE.

COMMENTS : PATIENT REQUIRES CLOSE FOLLOW-UP IN NEUROSURGERY AND IRCH
OPD FOR FURTHER MANAGEMENT. PROGNOSIS REMAIN GUARDED IN VIEW OF
RESIDUAL AND MALOIGNANT NATURE OF LESION. SHE MIGHT REQUIRE VP SHUNT
PLACEMENT.

ADVICE ON DISCHARGE

****F/U WITH NCCT HEAD ON 24/10/25****

TAB. LEVERA 250 MG BD TO CONTINUE

TAB. CEFUROXIME ²⁵⁰~~500~~ MG BD X 3 DAYS

TAB. PCM 500 MG SOS

TAB. PANTOP 20 MG OD BBF X 5 DAYS

TAB. EMSET 2 MG SOS

BETADINE PAINTING AT SUTURE SITE UNTIL SUTURES ARE REMOVED

SUTURE REMOVAL ON : 24/10/2025

> FOLLOW UP IN NSx-II OPD ON TUESDAY/ FRIDAY AT 9:00AM IN ROOM NO. 20 (PROF.
ASHISH SURI) WITH HISTOPATH REPORT (COLLECT FROM ROOM NO. 720)

Dr. Chirag Bansal



Dr. Chirag Bansal

जॉ. चिराग बंसल
Senior Resident (Neurology) / Senior Resident (MCh)
Department of Neurosurgery
संस्थान चिकित्सा विभाग
ए. पी. जे. आर. सिटी/A.I.I.M.S., New Delhi-110029